**FIG. 1**  
PRIOR ART



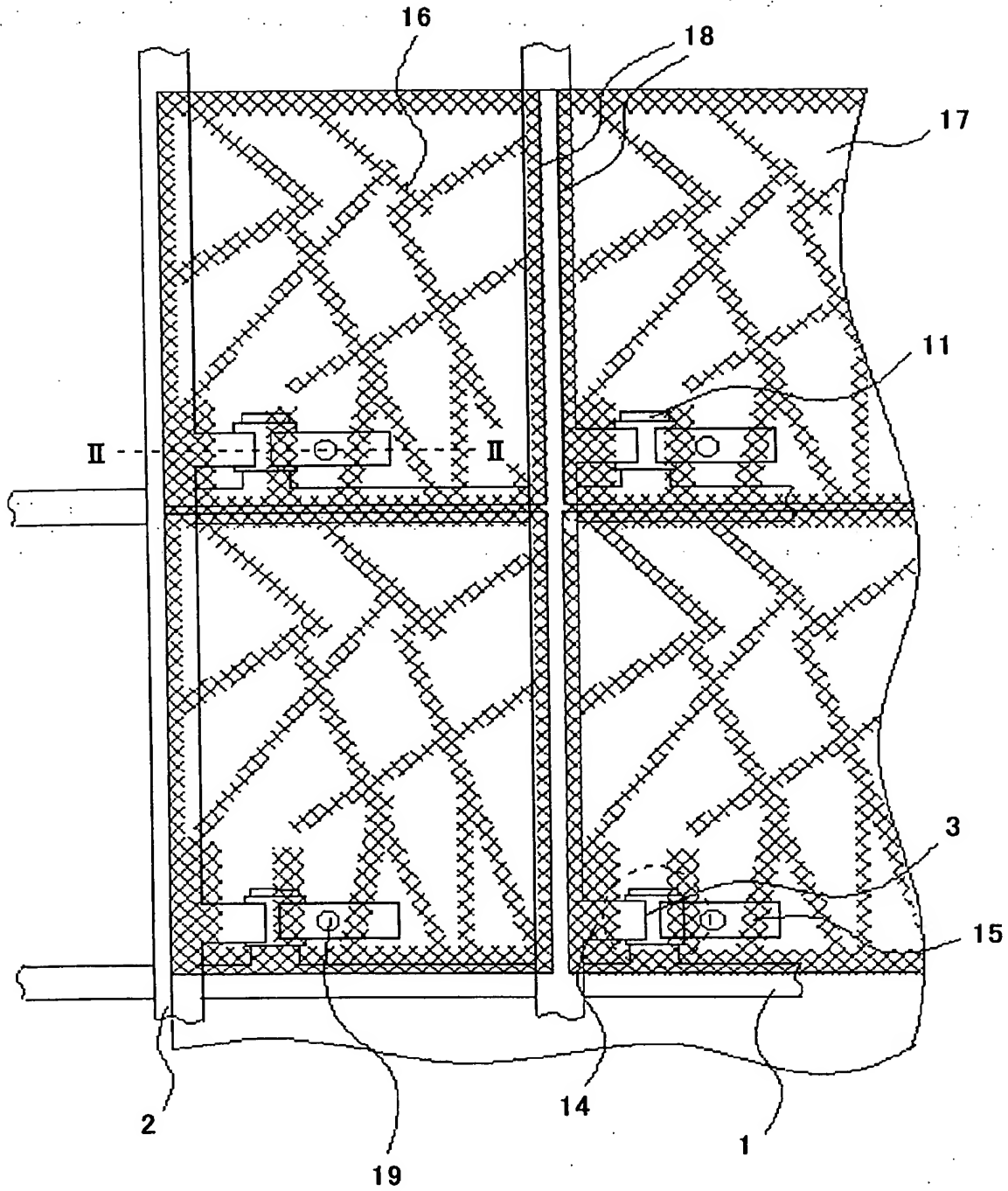

**FIG.2**  
PRIOR ART

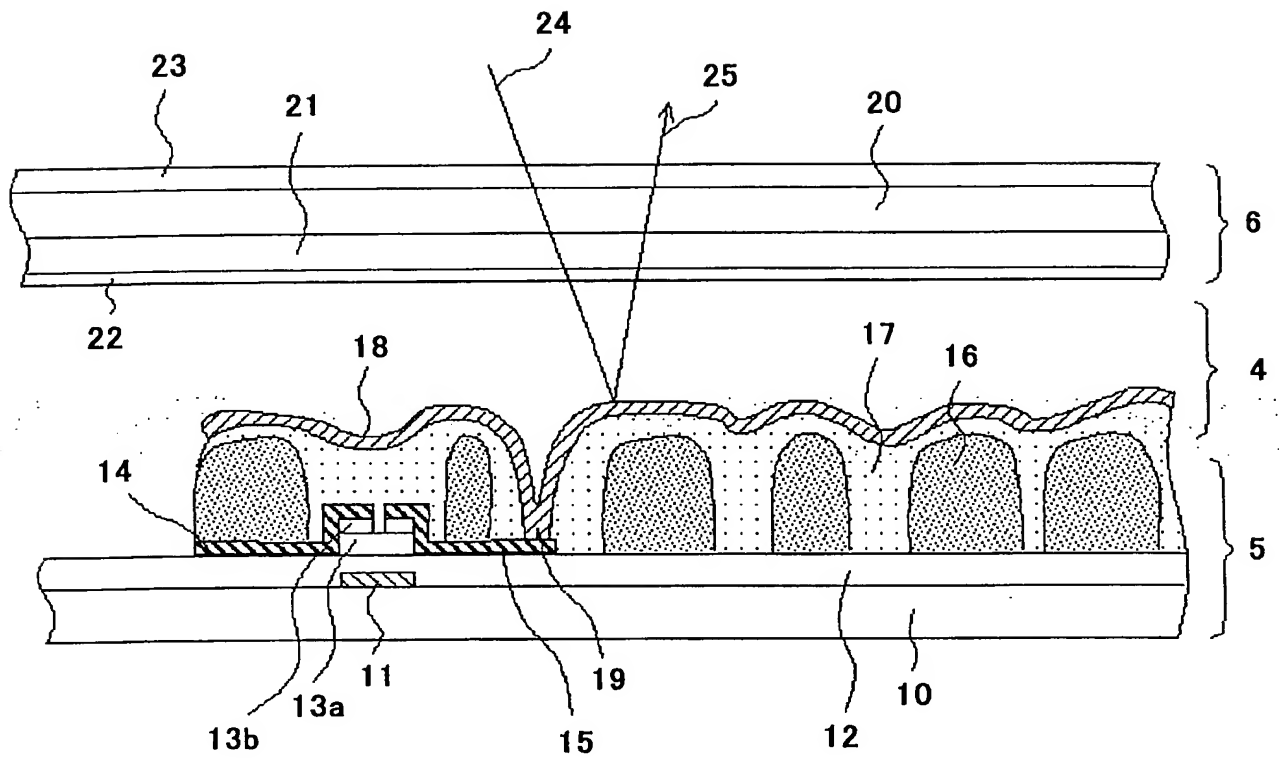

FIG.3A

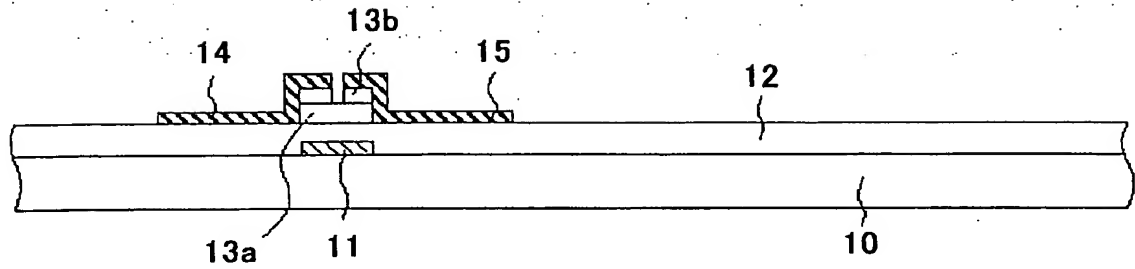

FIG.3B

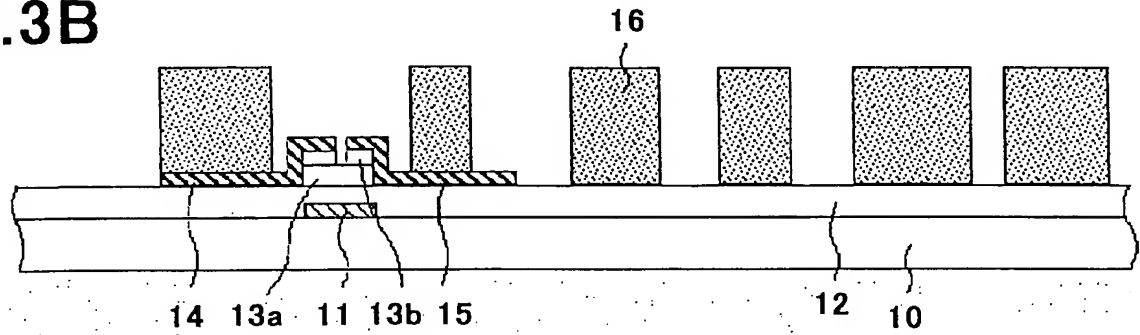

FIG.3C

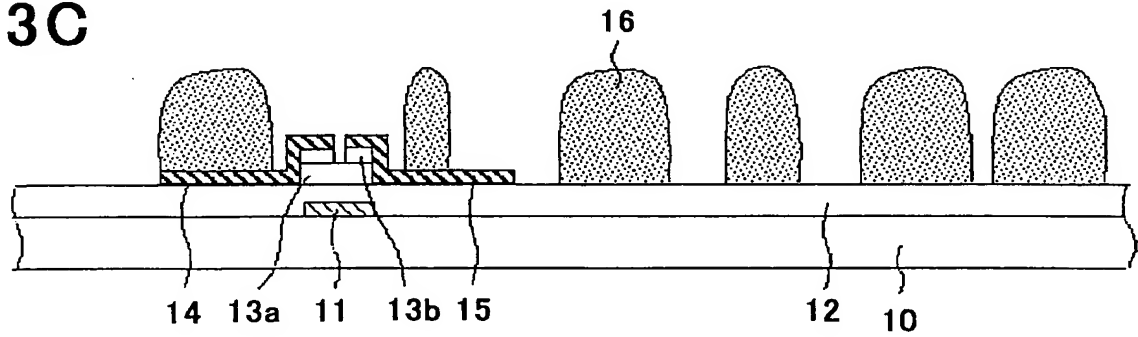

FIG.3D

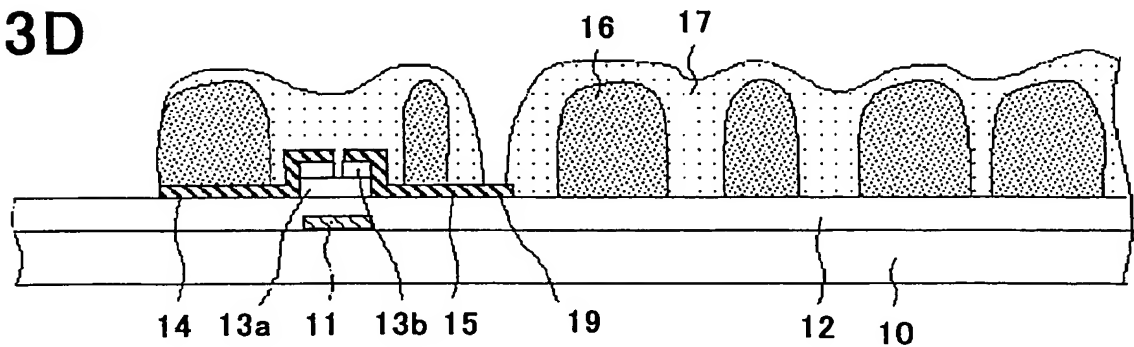

FIG.3E

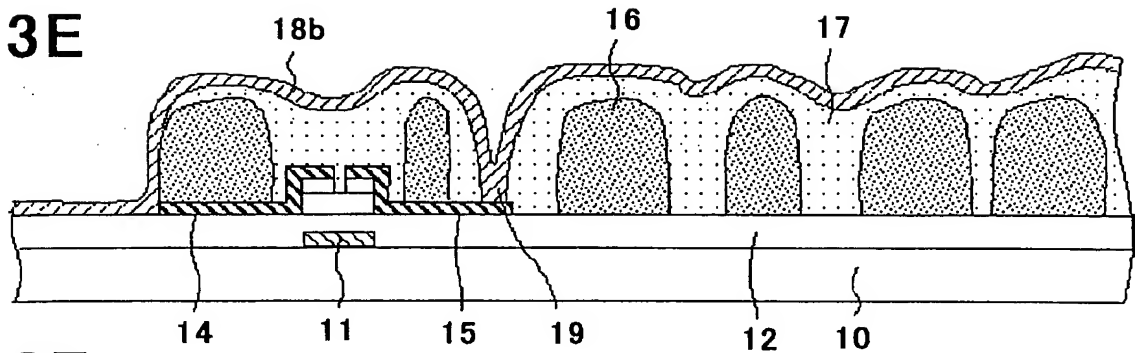

FIG.3F

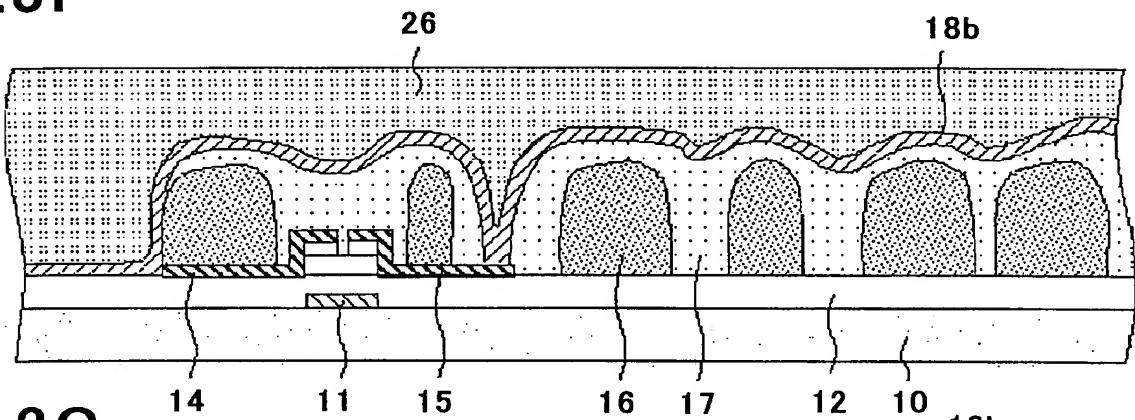

FIG.3G

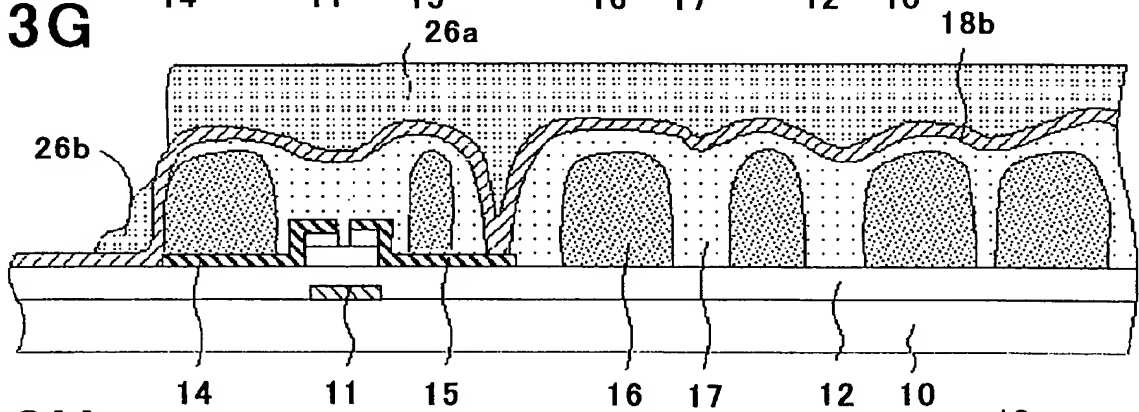

FIG.3H



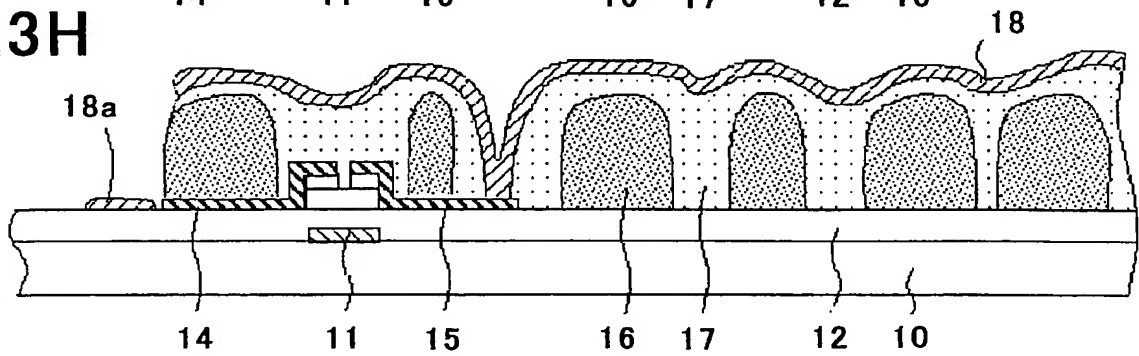

Case	Age	Sex	Duration	Location	Findings	Diagnosis
1	25	M	10 years	Right eye	Large, well-circumscribed, pigmented lesion	Benign melanocytic nevus
2	35	F	5 years	Left eye	Small, pigmented lesion	Benign melanocytic nevus
3	45	M	15 years	Right eye	Large, pigmented lesion with irregular borders	Malignant melanoma
4	55	F	20 years	Left eye	Small, pigmented lesion	Benign melanocytic nevus
5	65	M	30 years	Right eye	Large, pigmented lesion with irregular borders	Malignant melanoma
6	75	F	40 years	Left eye	Small, pigmented lesion	Benign melanocytic nevus
7	85	M	50 years	Right eye	Large, pigmented lesion with irregular borders	Malignant melanoma
8	95	F	60 years	Left eye	Small, pigmented lesion	Benign melanocytic nevus

FIG. 5

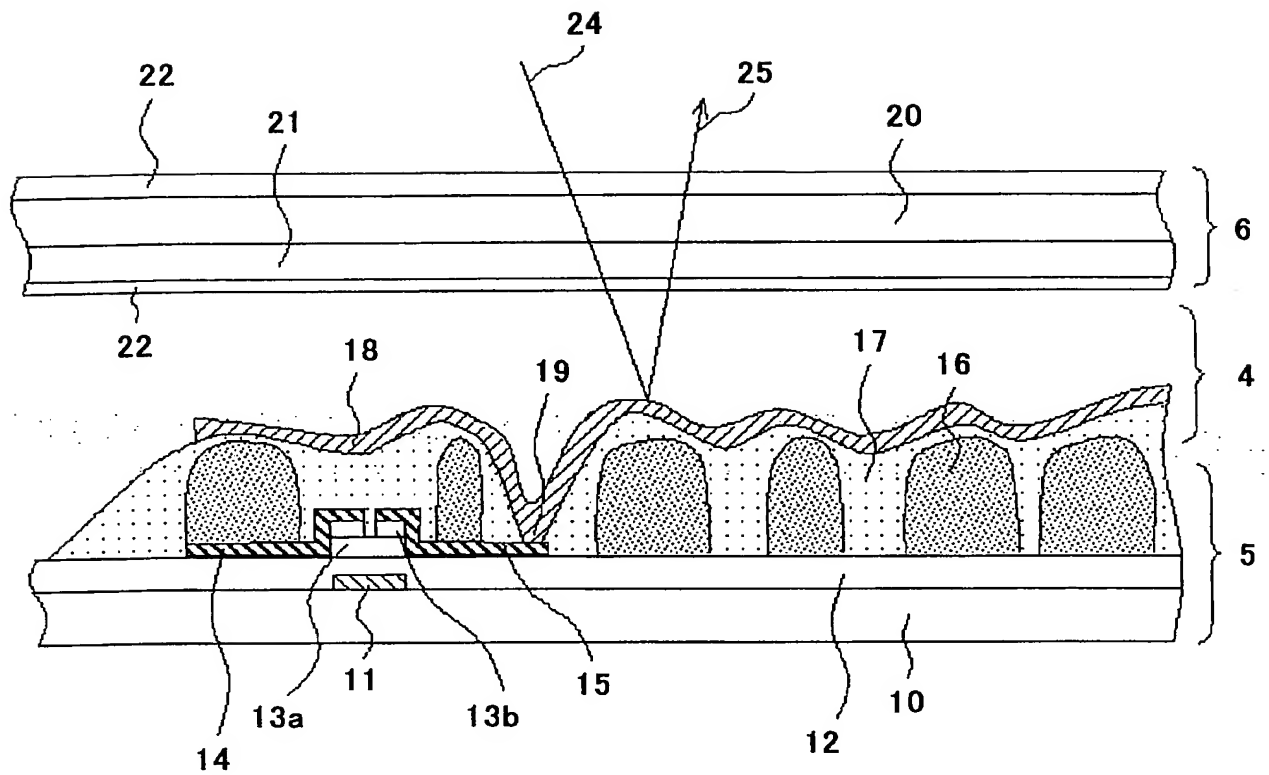

FIG.6A

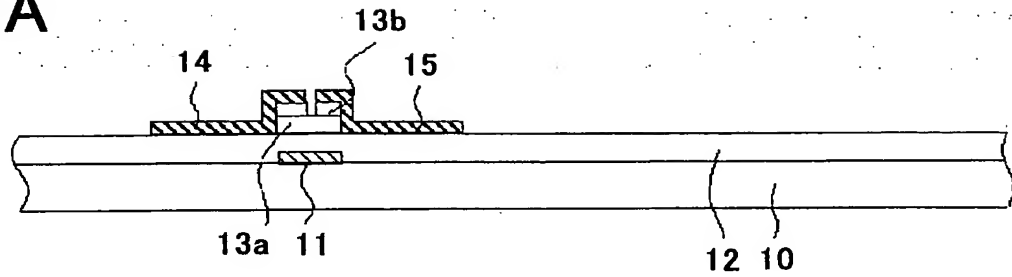

FIG.6B

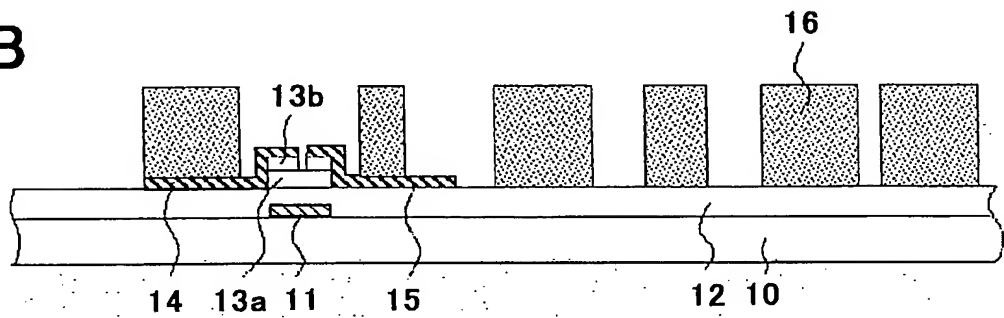

FIG.6C

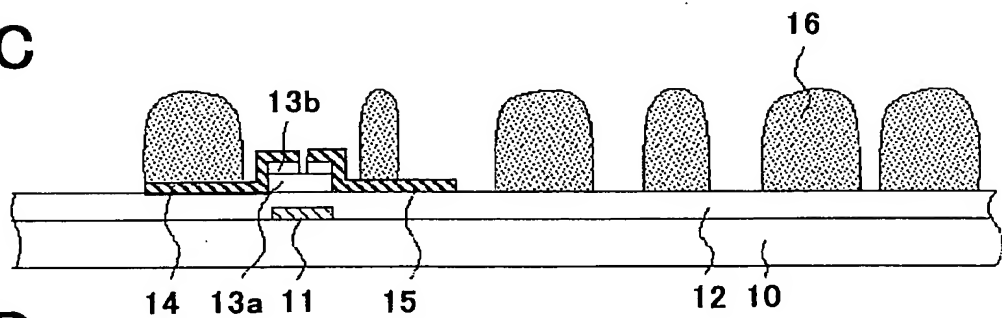

FIG.6D

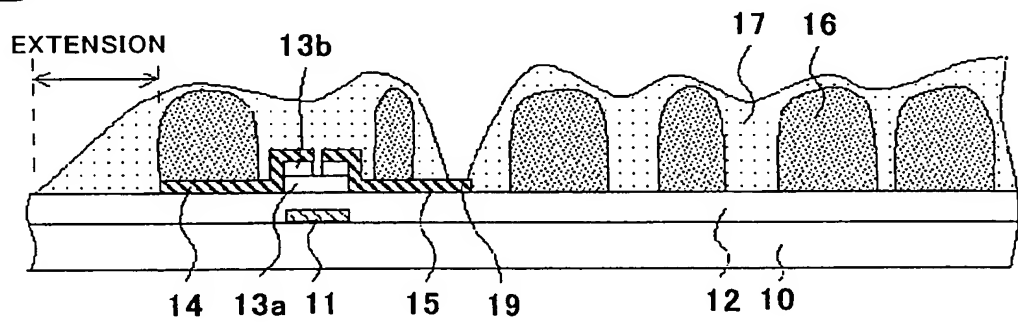

FIG.6E

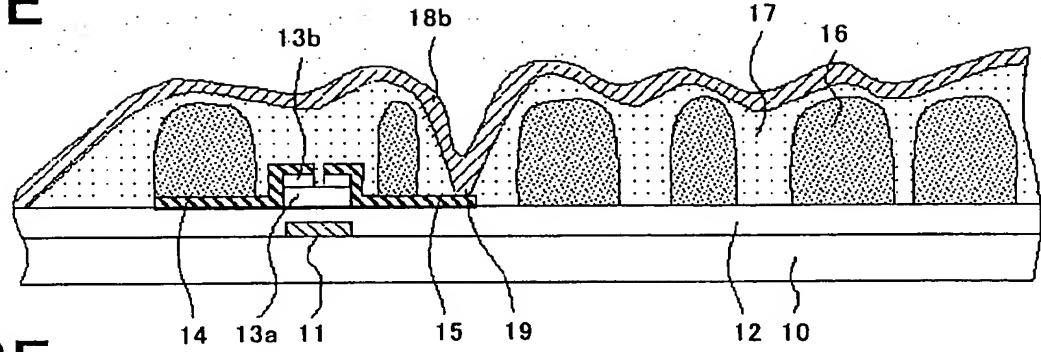

FIG.6F

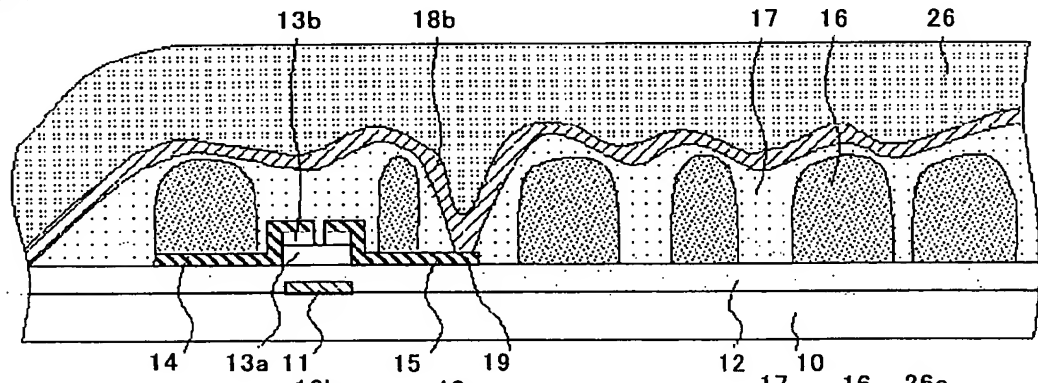

FIG.6G

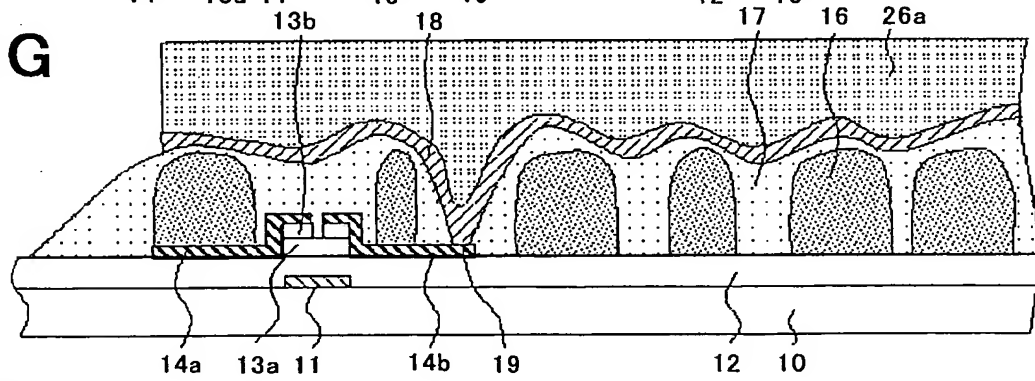

FIG.6H

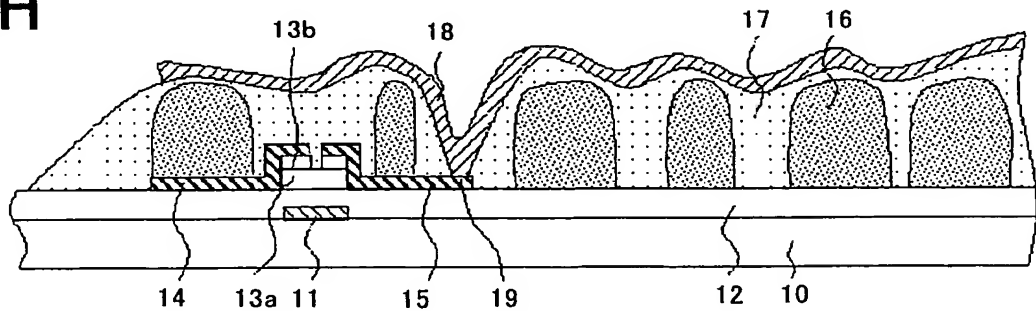

FIG.7

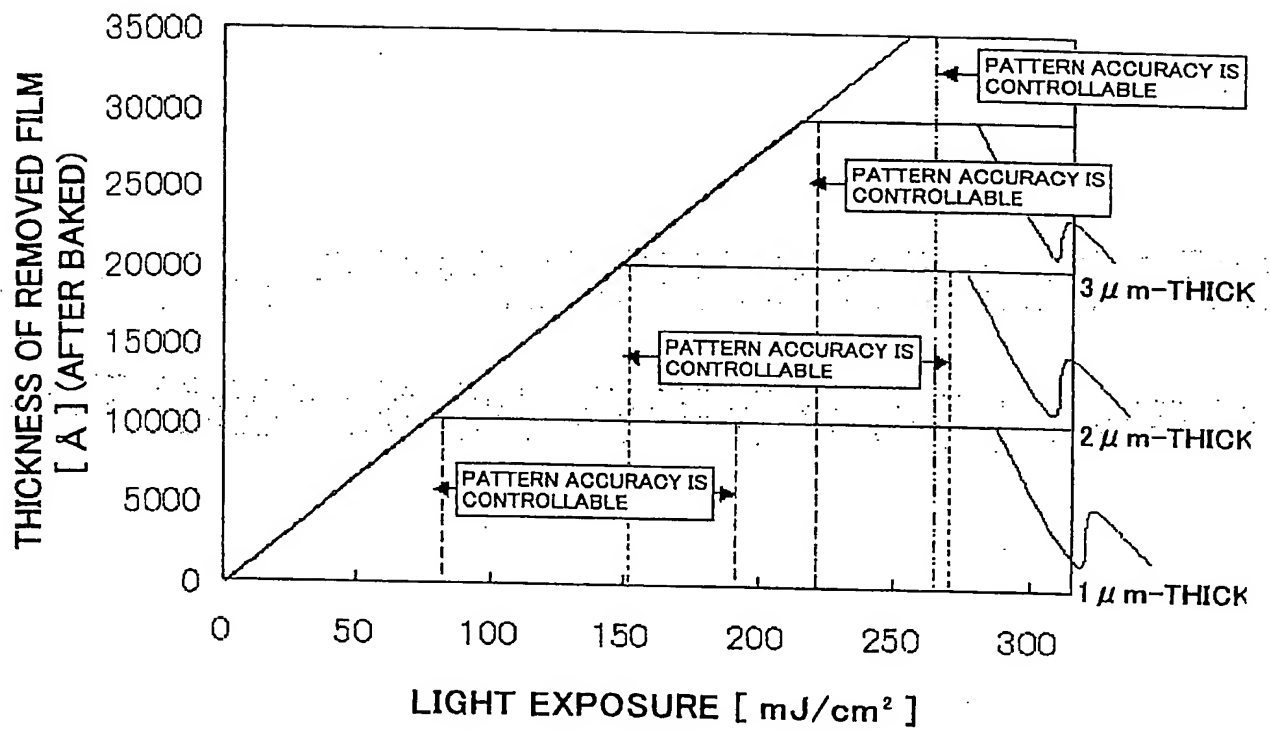

FIG.8

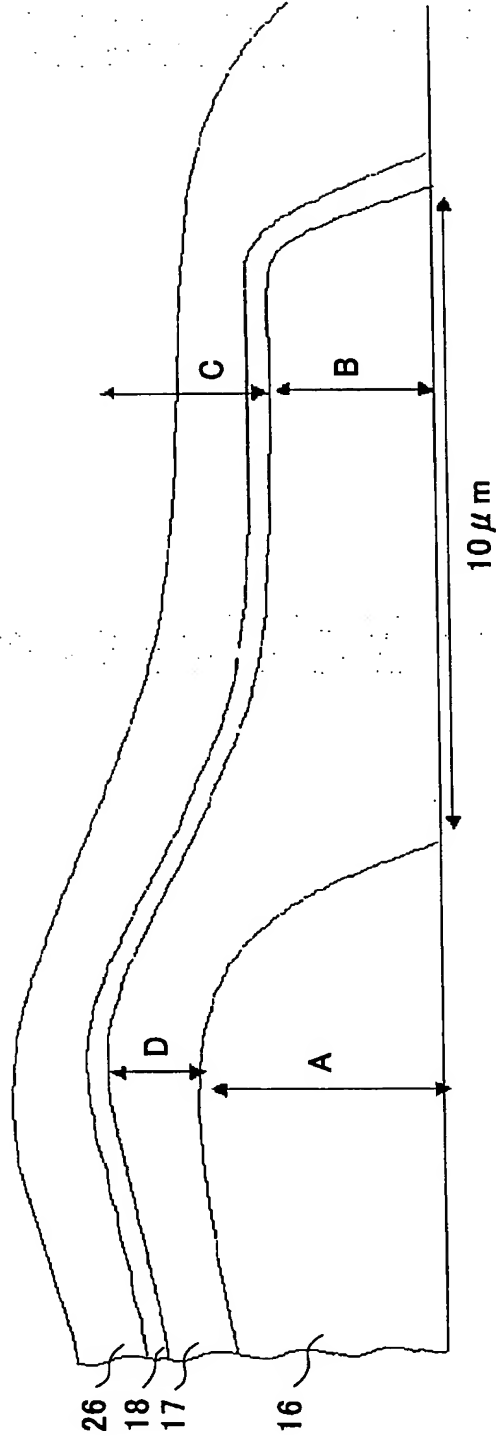

FIG.9

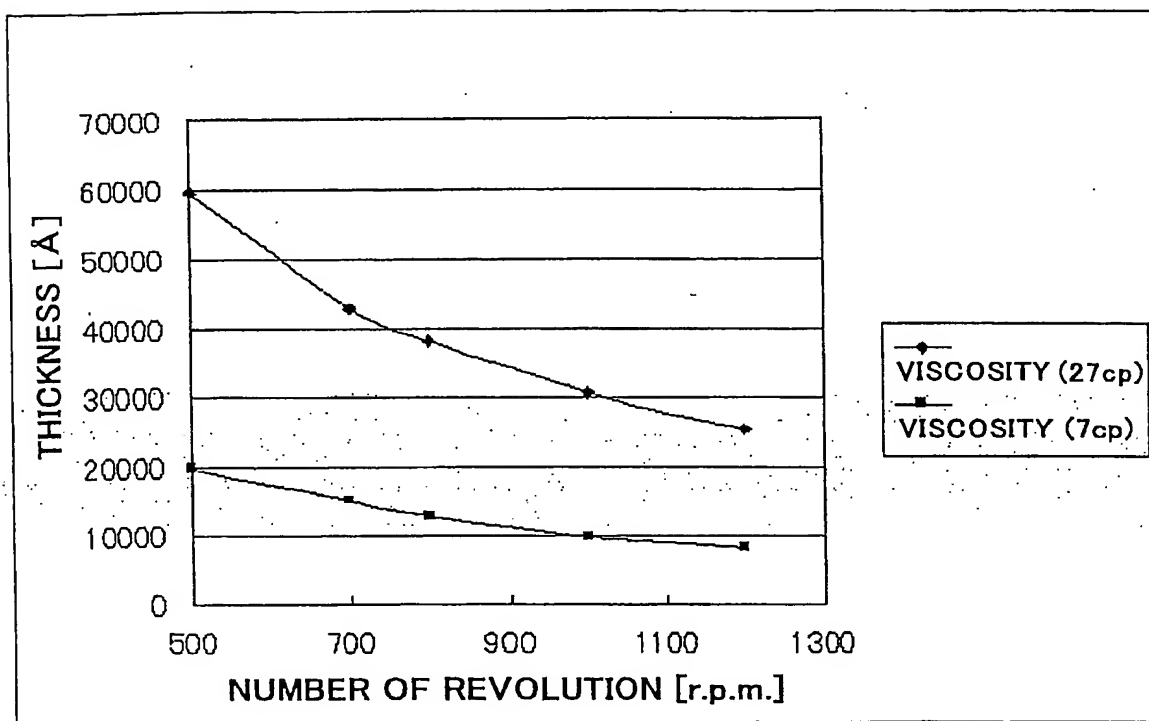

FIG.10A

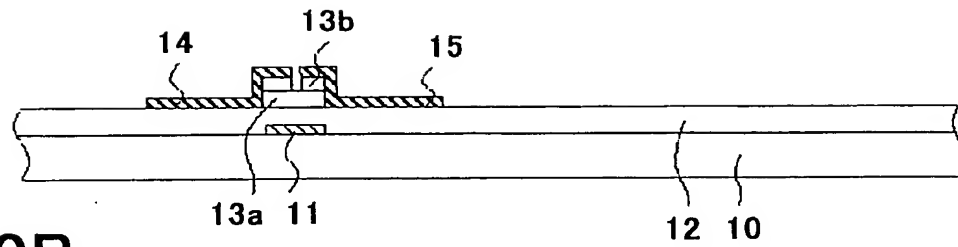

FIG.10B

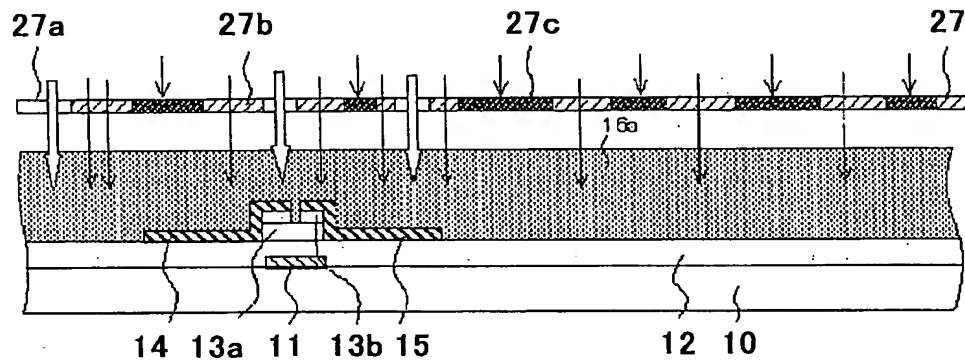

FIG.10C

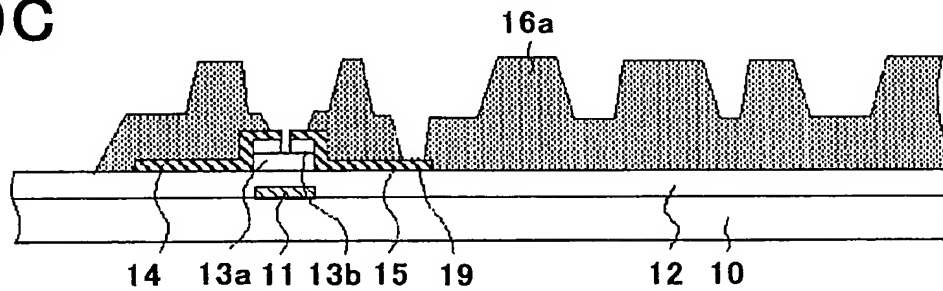

FIG.10D

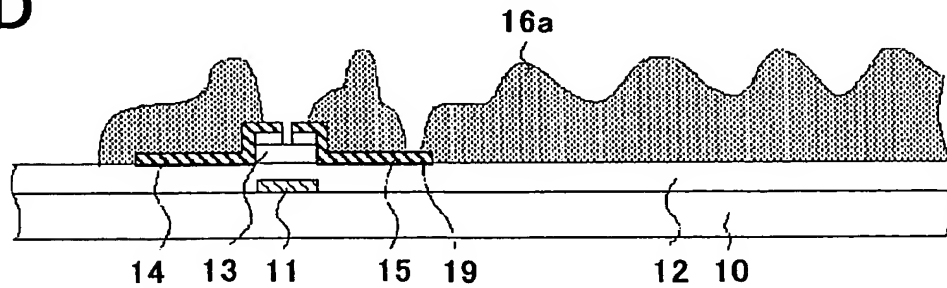

FIG.10E

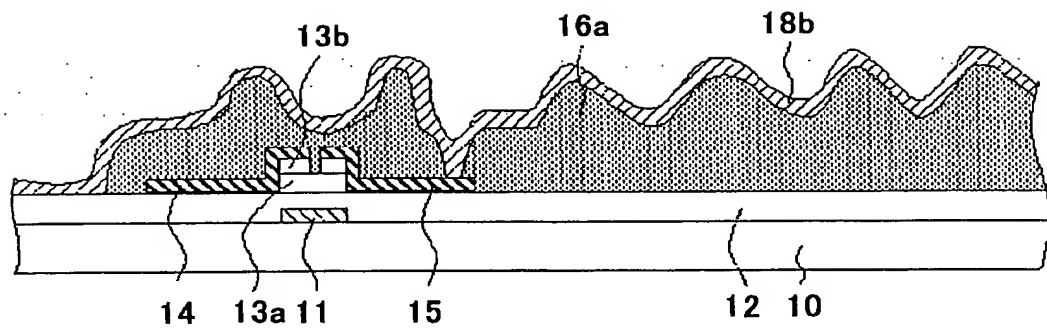

FIG.10F

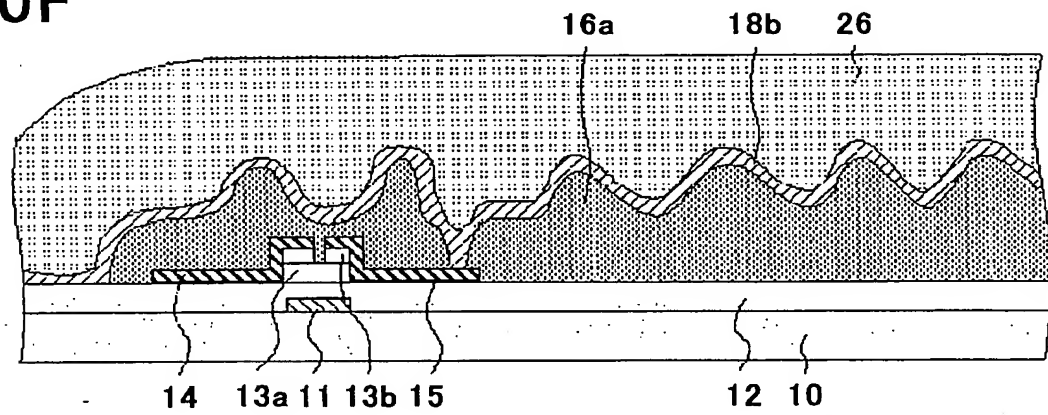

FIG.10G

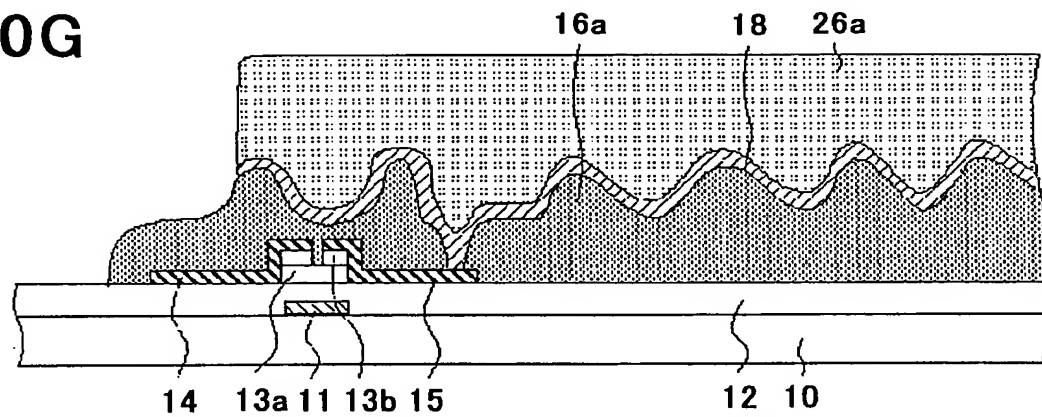

FIG.10H

